

Heritage College of Osteopathic Medicine

Cubital Venipuncture

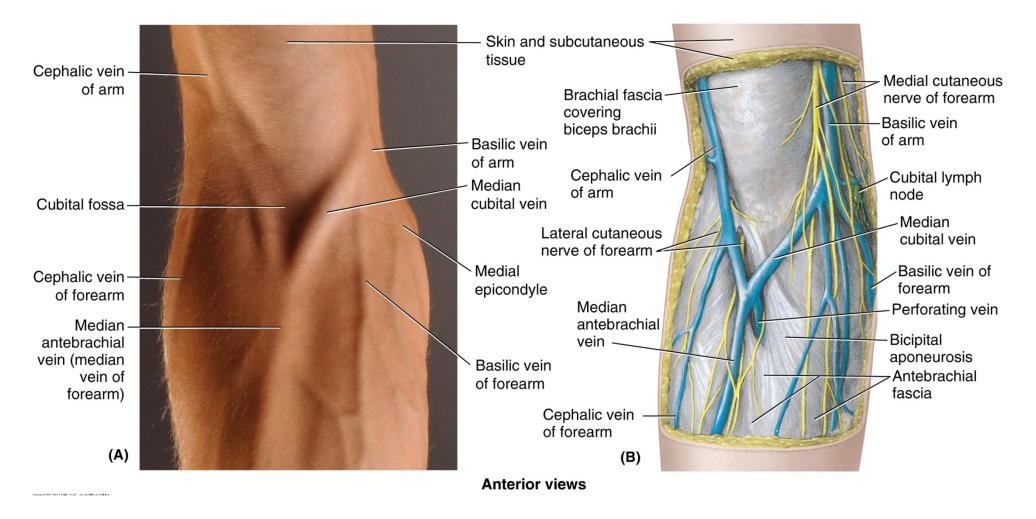

2006 Moore & Dalley COA



Heritage College of Osteopathic Medicine

Intercostal Nerve Block

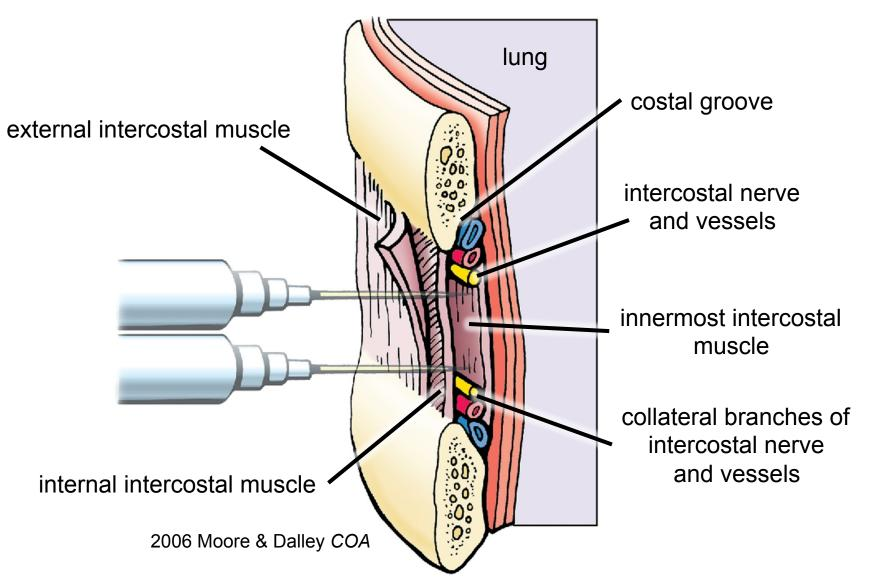



Heritage College of Osteopathic Medicine

Breast Cancer

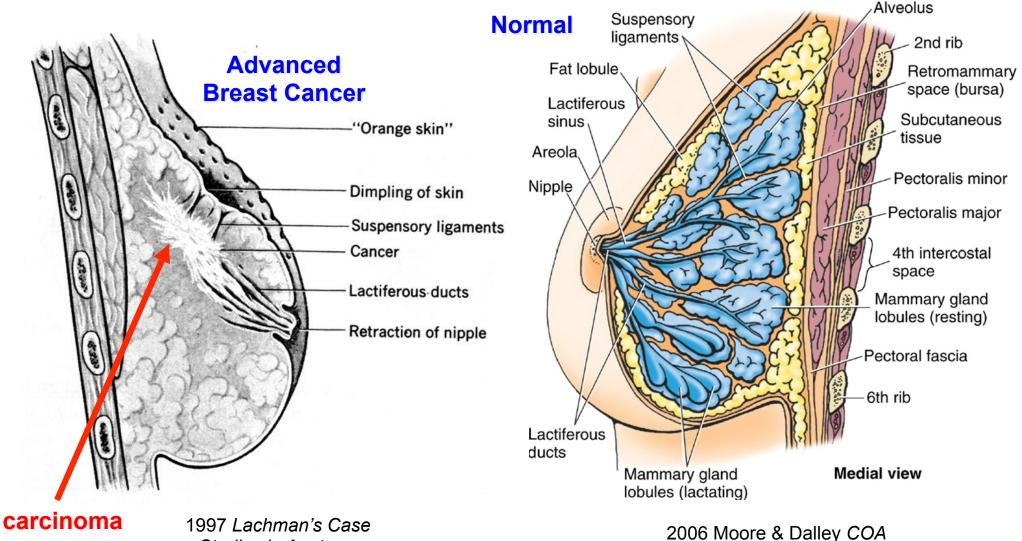

Studies in Anatomy



Heritage College of **Osteopathic Medicine**

Breast Cancer

Normal craniocaudal mammogram Subcutaneous fat_ Nipple Nipple_ Mammilary ducts and aerolar ducts Glandular body. Mass Cooper's ligaments .

info.med.yale.edu/intmed/cardio/imaging/references/ normal_mammo_ref/craniocaudal_mammo_norm.gif info.med.yale.edu/intmed/cardio/imaging/findings/ mammo_malignant_tumor/graphics/rad2.gif

Oblique mammogram with carcinoma



Breast Cancer

Lymphatic Drainage

